Anatomia stoðkerfisins: Eru til Ortopediskar taugar?



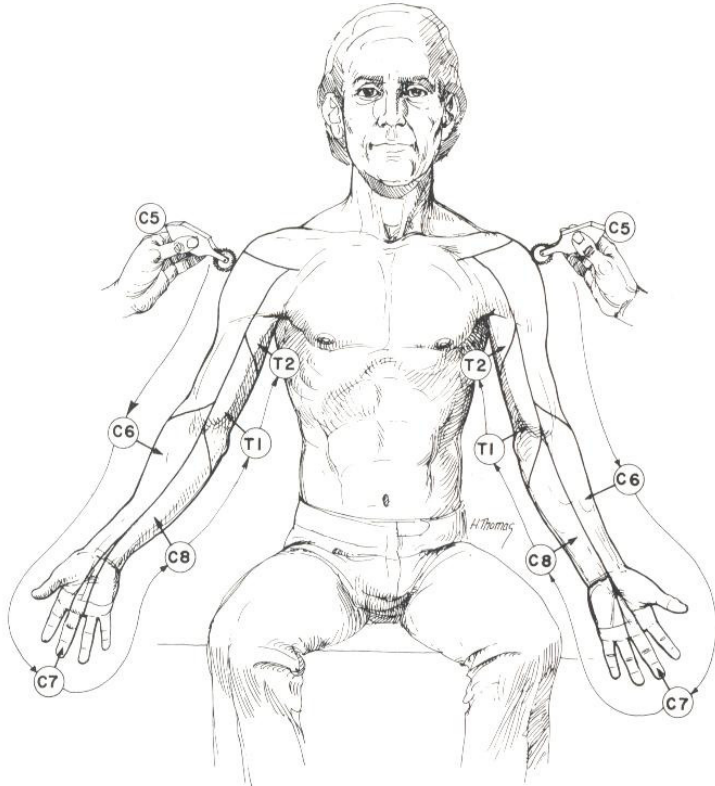

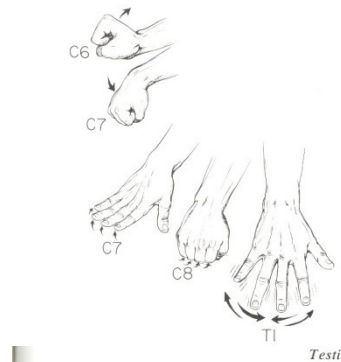

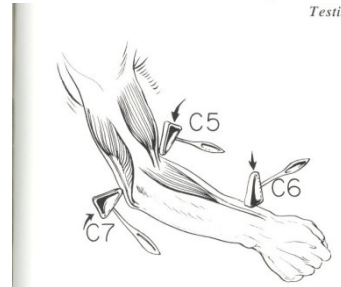

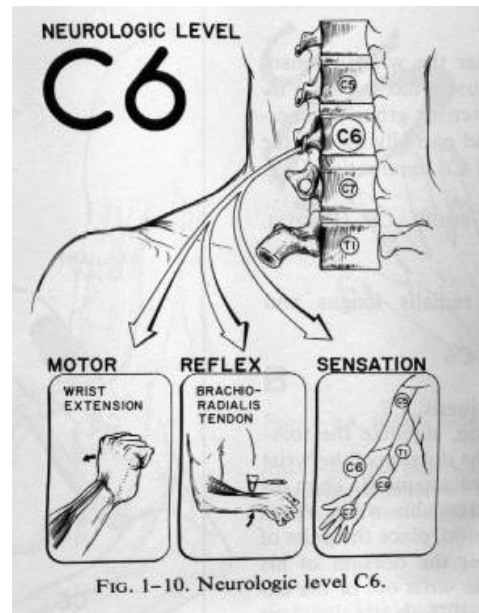

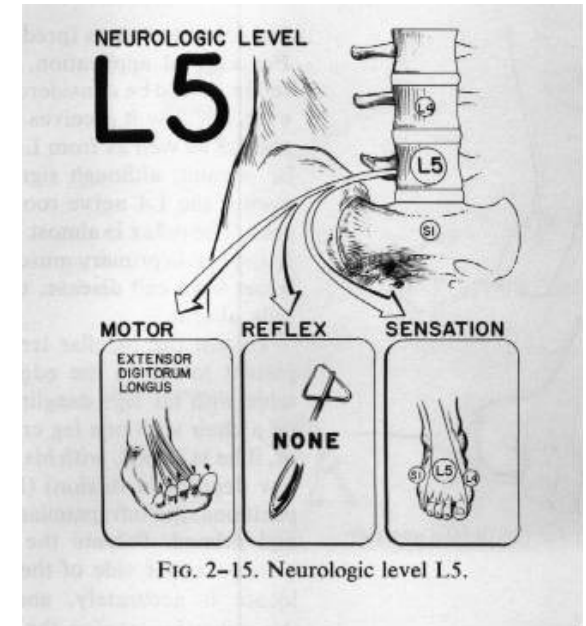

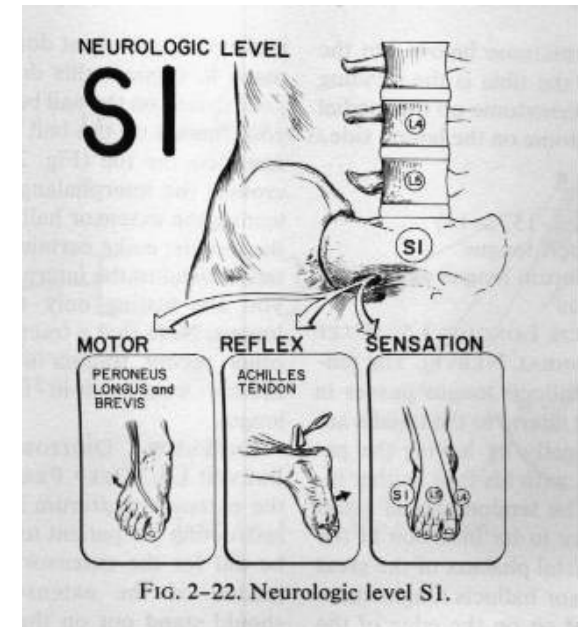

“Lausn eða vandamál”!



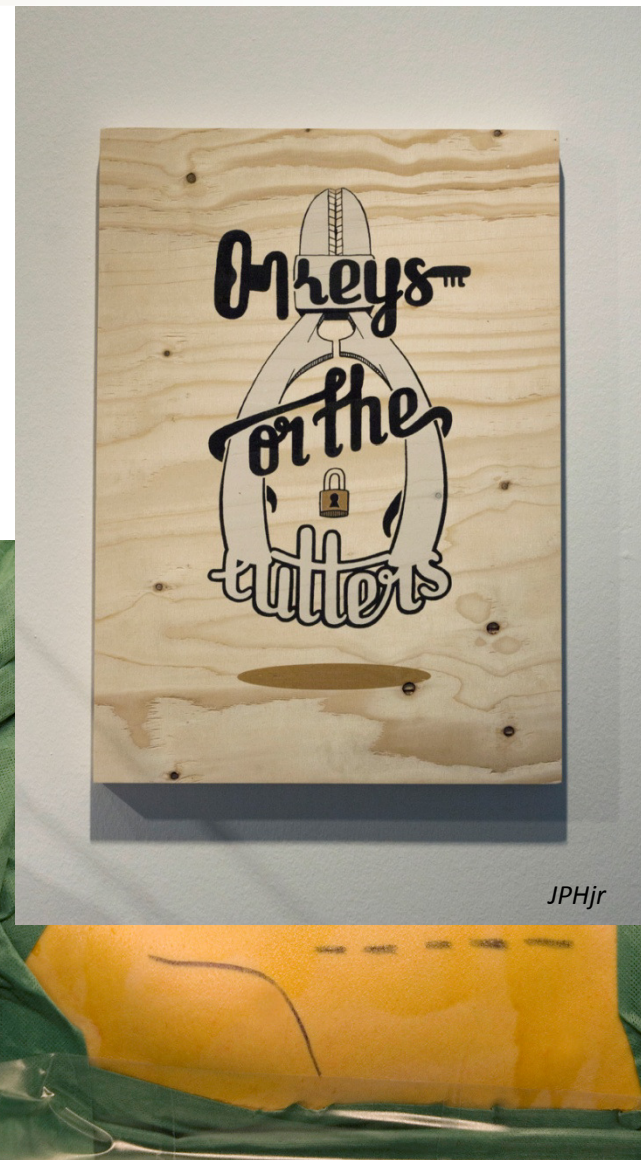

“Verkur í hné”!



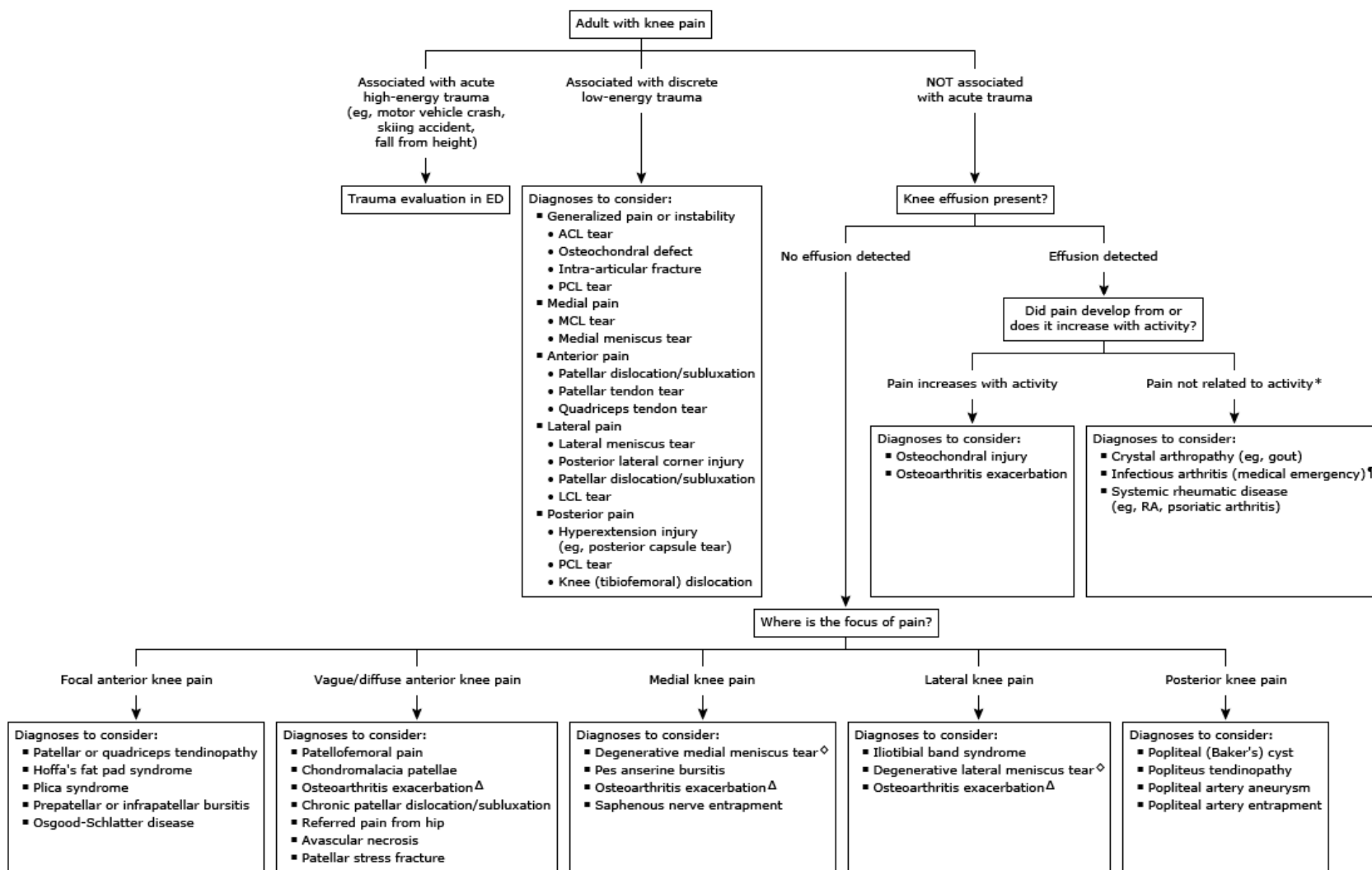

“Samband”: hné, mjöðm, bak ?

